

MMed and DCH Lectures

Congenital heart disease II

July 19, 2021

Prof Trevor Duke

Congenital heart disease: pathophysiology

Week 1. Acyanotic (75%)

- Left to right shunts (VSD, PDA, ASD, AVSD)
- Left ventricular outflow tract obstruction

Week 2. cyanotic

- Obstructed right ventricular outflow tract
- Mixing lesions

Pulmonary hypertension

Presentations of cyanotic CHD

- The infant or child with cyanotic episodes
- The newborn who is cyanosed or soon after at birth

Case

- 4-month-old boy presents with seizures and collapse occurring when upset and crying
- Normal looking infant, pulses normal
- Chest hyperinflation but auscultation clear, no hepatomegaly
- Mild cyanosis, SpO₂ 88%
- Differential diagnosis...?

Differential diagnosis

- Respiratory event
 - breath holding
 - aspiration
- Neurological events?
 - Seizures, infantile spasms?
- Tetralogy of Fallot
 - Cyanosis and desaturation, especially when upset
 - Murmur of PS
 - Chest xray
- Arrhythmia?
 - ECG



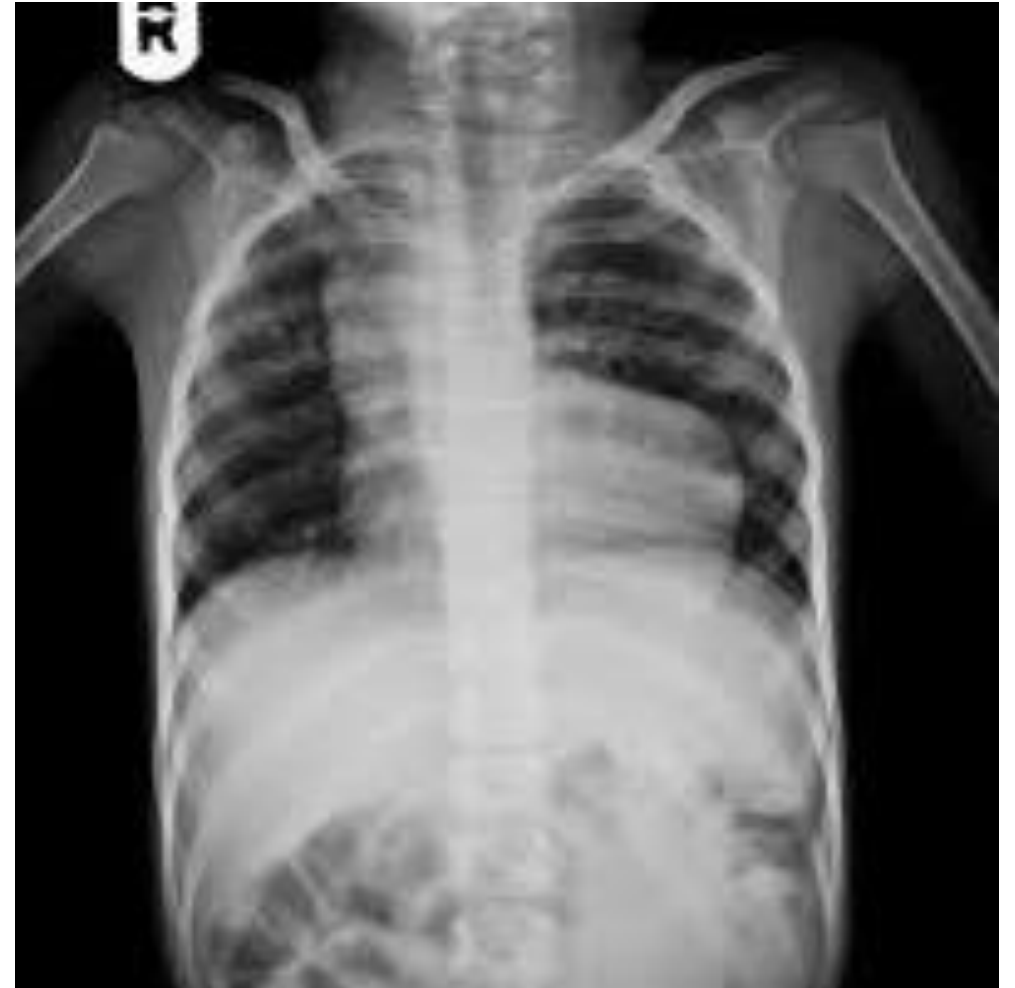

Cyanotic heart disease

- Deoxygenated blood from the systemic veins (SVC / IVC) is being directed back into the systemic arterial circulation, bypassing the lungs (right-to-left shunt).
- In **Tetralogy of Fallot**
 - Pulmonary blood flow reduced by obstruction to RVOTO (**PS** and **RV infundibular hypertrophy**)
 - Septal defect (**VSD**) which means blood preferentially follows the “path of least resistance” through the “**over-riding**” aorta.

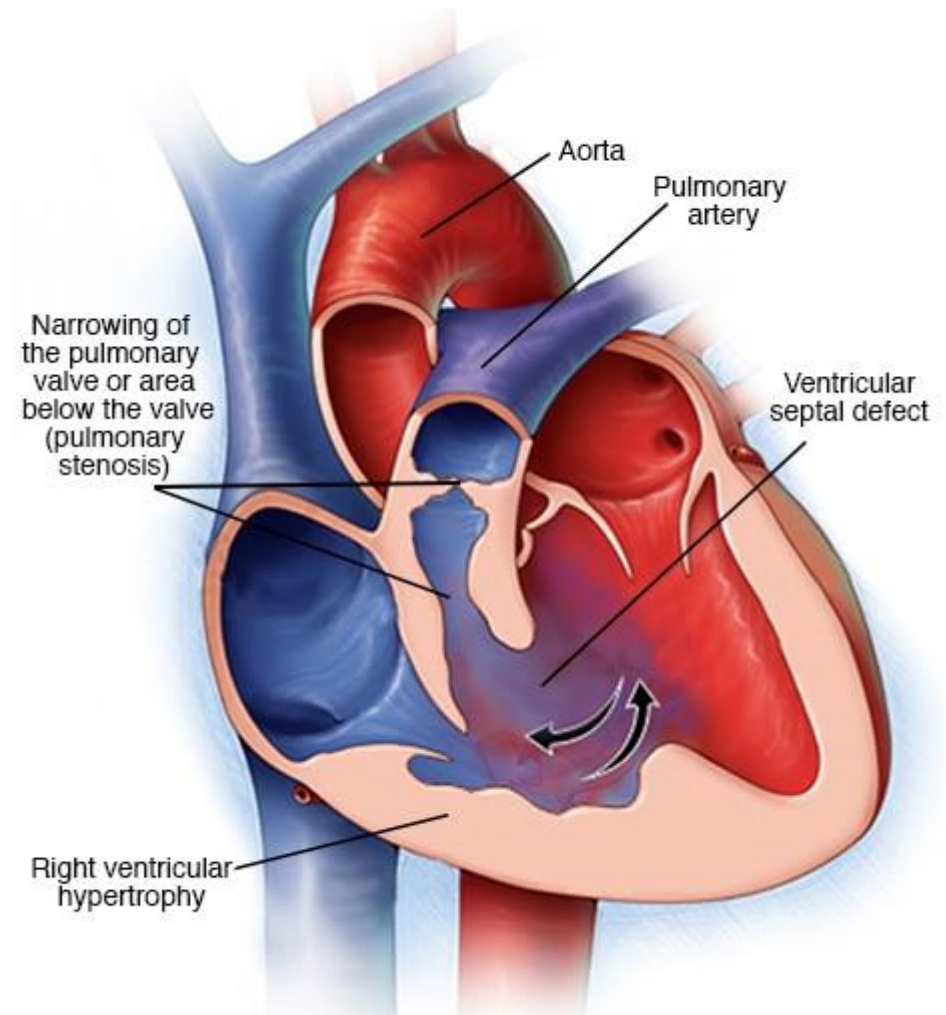

- Normally *not* cyanosed at birth
- SpO₂ may be low or normal in first week of life
- Development of cyanotic spells in first 6 months of life
- ESM upper left sternal edge (pulmonary area), radiates to back

Treatment of cyanotic spells

- Calm the child if distressed
- Oxygen
- IM morphine
- IV fluid bolus
- Propranolol
- 'Squatting' / knee-chest position increases SVR → less R-L shunt → increased pulmonary blood flow





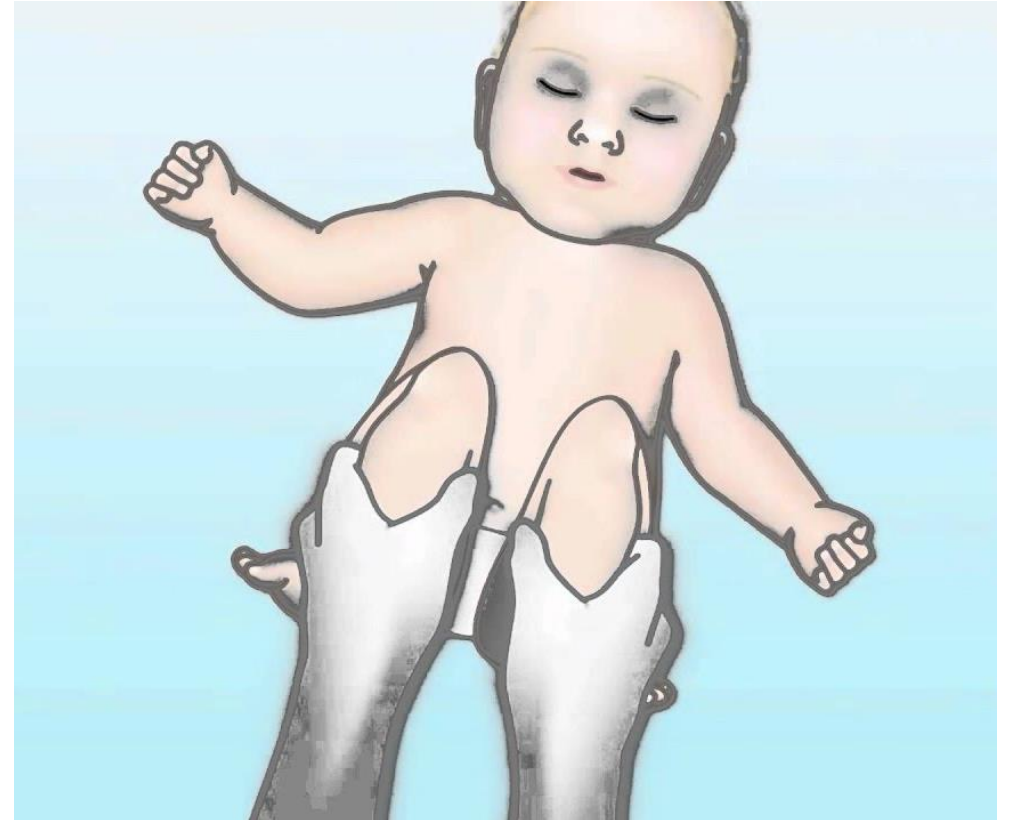

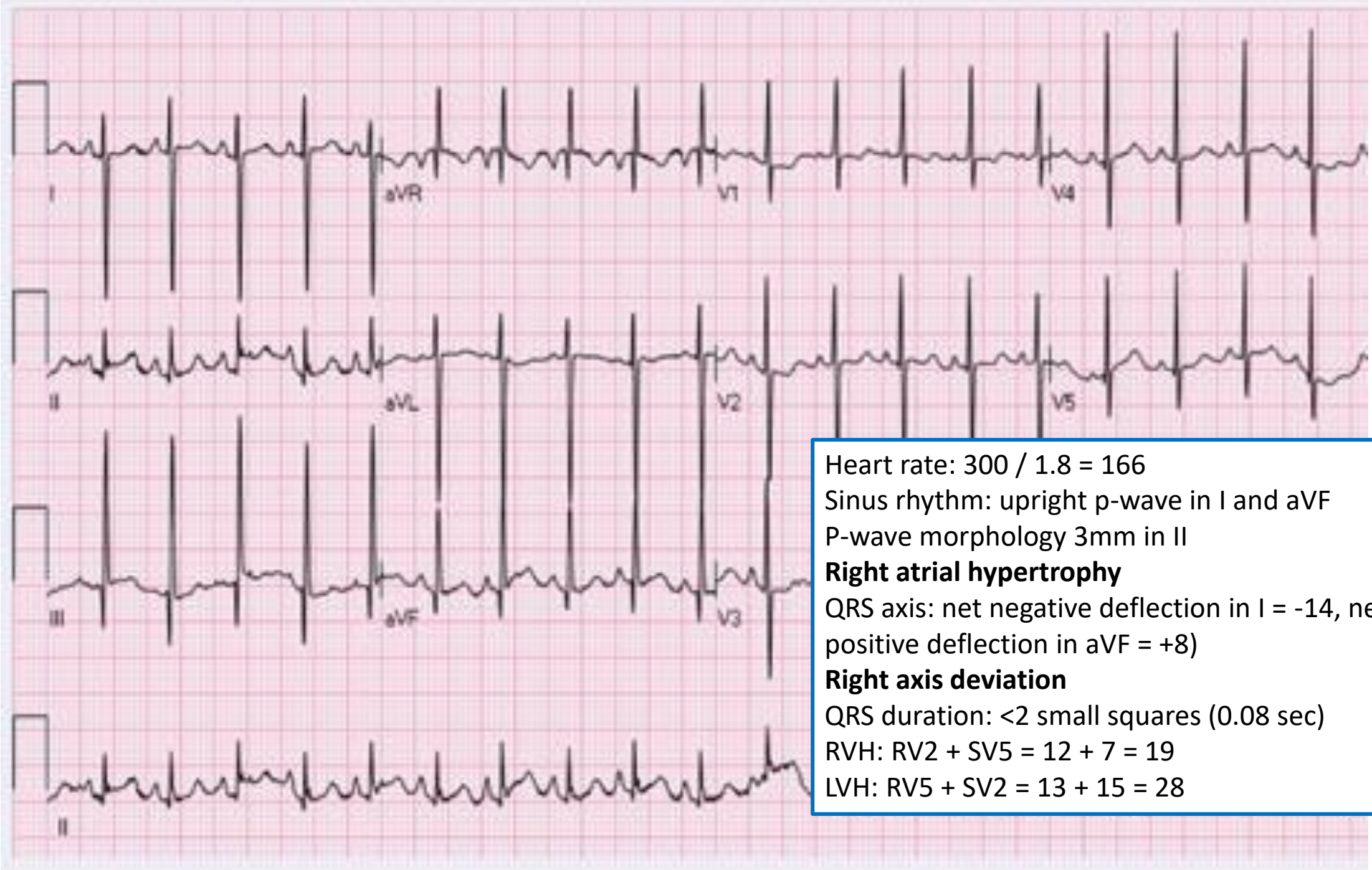

Heart rate: $300 / 1.8 = 166$
Sinus rhythm: upright p-wave in I and aVF
P-wave morphology 3mm in II
Right atrial hypertrophy
QRS axis: net negative deflection in I = -14, net positive deflection in aVF = +8)
Right axis deviation
QRS duration: <2 small squares (0.08 sec)
RVH: $RV2 + SV5 = 12 + 7 = 19$
LVH: $RV5 + SV2 = 13 + 15 = 28$

ECG: Tetralogy of Fallot

Right axis deviation (RVH)

Peaked p-waves (RAH)

Not all are present in all children,
especially at initial presentation



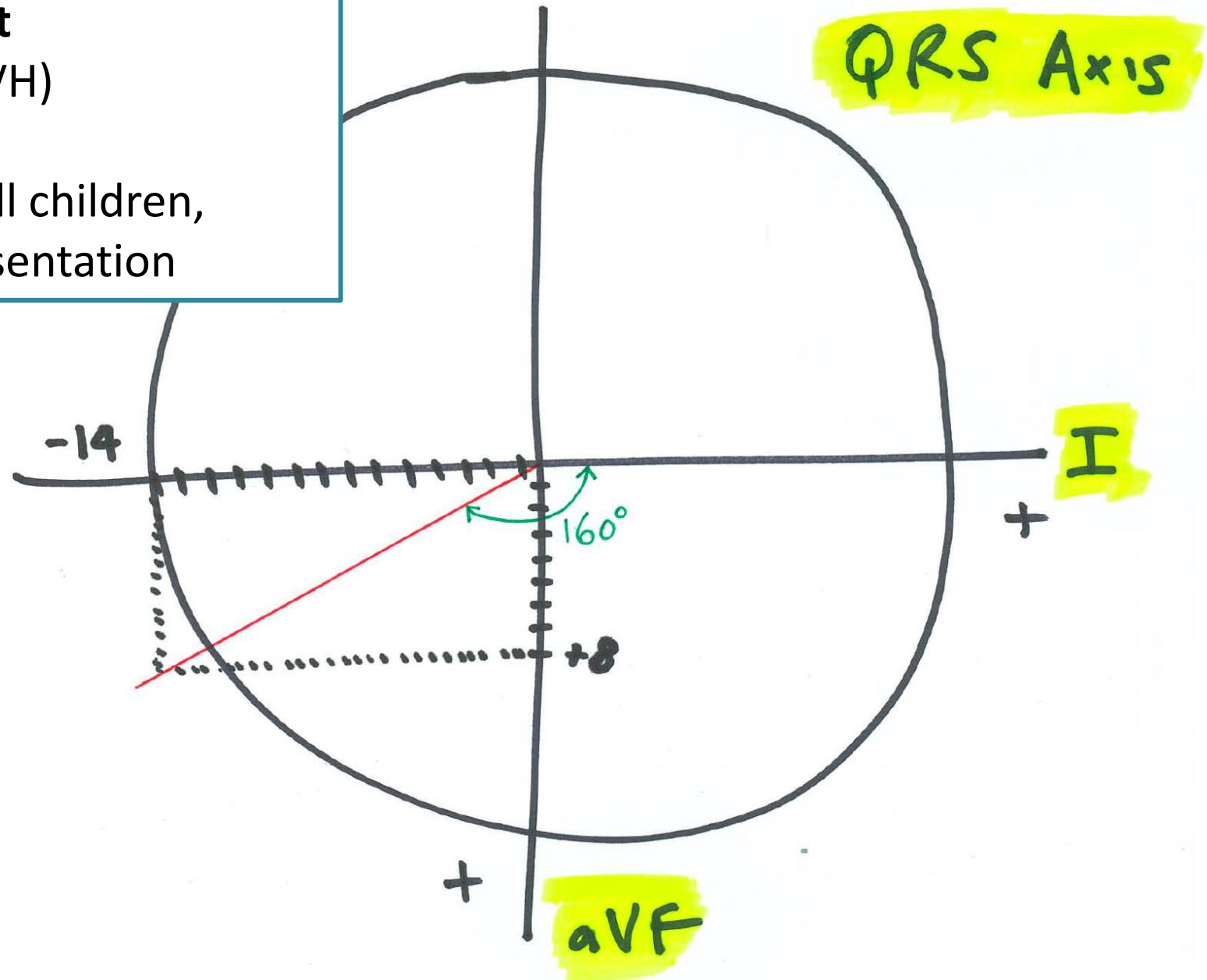

QRS axis age changes

Age	Mean	Range
1 - 3 months	+70°	+10° to +125°
3 months - 3 years	+60°	+10° to +110°
3 years +	+60°	+20° to +120°
Adult	+50°	-30° to +105°

Complications of Tetralogy of Fallot

Stroke

Cerebral abscess

- Right to left shunt (no lung filter for bacterial micro-emboli)
- Hypoxia increases anaerobic bacteria
- Hyperviscosity leads to slow blood flow in brain



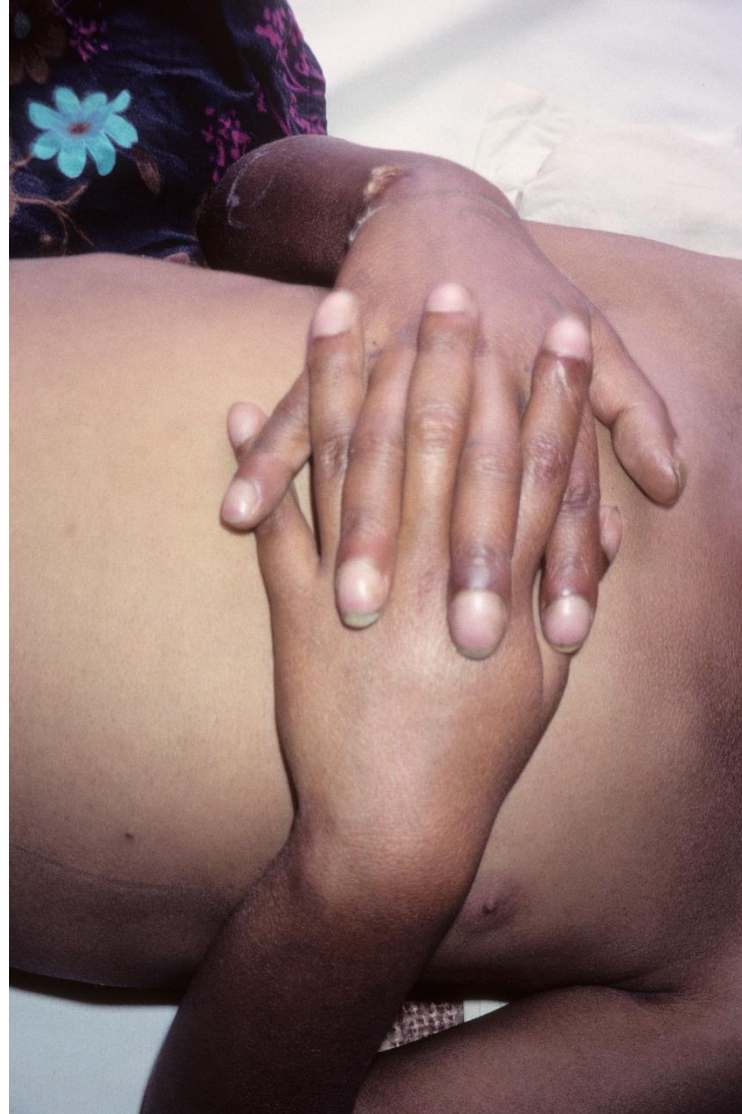

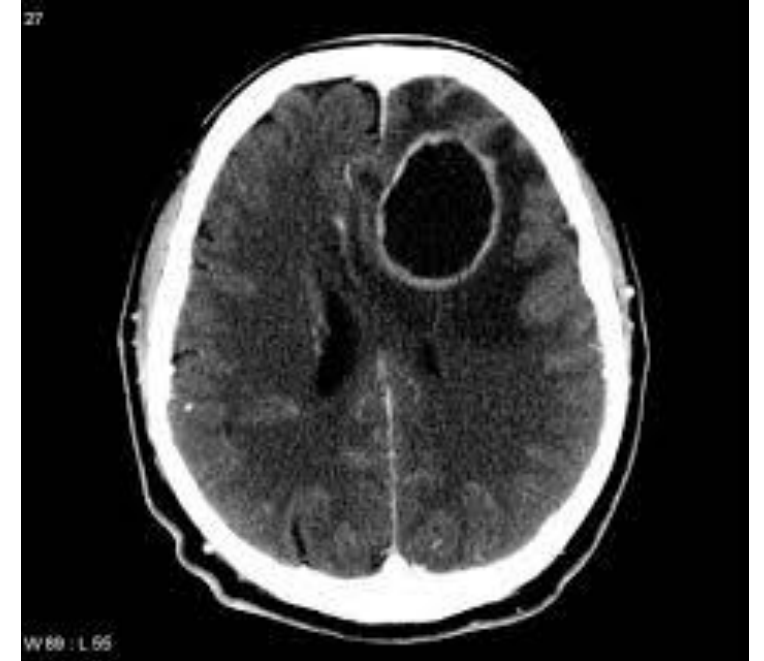

Management of Tetralogy of Fallot

- Advise parents on home care of cyanotic spells
- Propranolol
- Reduce hyperviscosity (if Hb >15-17 g/dL)
- Surgery:
 - I. complete repair
 - II. shunt (subclavian A to pulmonary A on same side) – prosthetic tube graft (Blalock-Taussig-Thomas* shunt)
- Long term complications (post correction):
 - Recurrent RVOTO
 - Pulmonary regurgitation – may need valve replacement
 - Arrhythmias (30%) in adults (atrial and ventricular)

* Vivien Thomas. “Something the Lord Made” Alfred Blalock, Helen Taussig

The newborn with cyanosis

1. The neonate who is *well at birth* then collapses with *shock* in the first week
 - I. Congenital heart disease (duct dependent lesion, such as coarctation, HLHS)
 - II. Sepsis
 - III. Metabolic – inborn error of metabolism hyperammonaemia
 - IV. Asphyxia (SIDS)
2. The neonate who is *cyanosed from the first day of life*
 - I. Birth asphyxia
 - II. Pneumonia / sepsis
 - III. Congenital heart disease (e.g. Transposition of the Great Arteries)
 - IV. Other congenital airway / lung abnormalities (such as diaphragmatic hernia)

Transposition of the Great Arteries

- Aorta arises from RV
- Pulmonary artery arises from LV
- *Parallel* circulations – incompatible with life
- Need **mixing** to survive even a few minutes of extra-uterine life: PFO, duct, VSD



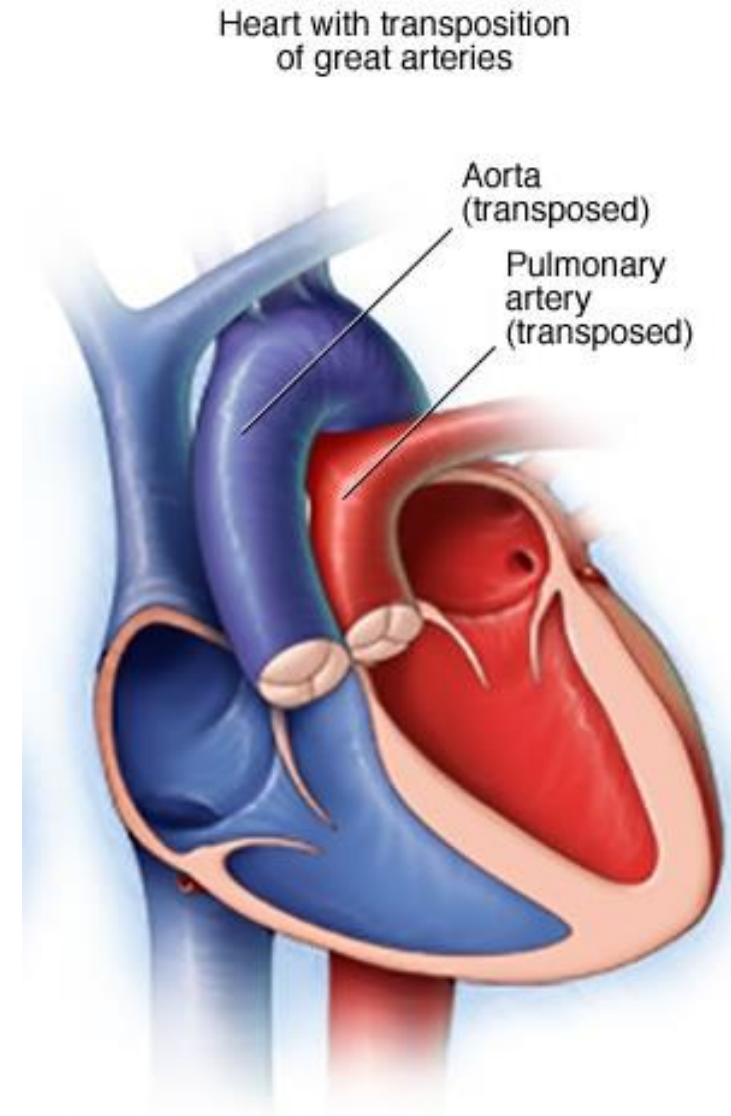

Presentation of TGA

- Cyanosis in early hours of life, progresses over first days
- Metabolic (lactic) acidosis
- Baby is blue, tachycardia, right ventricular impulse ++
- Often no murmur
- Cardiac surgery required but baby can be normal (usually no chromosome or other problems)



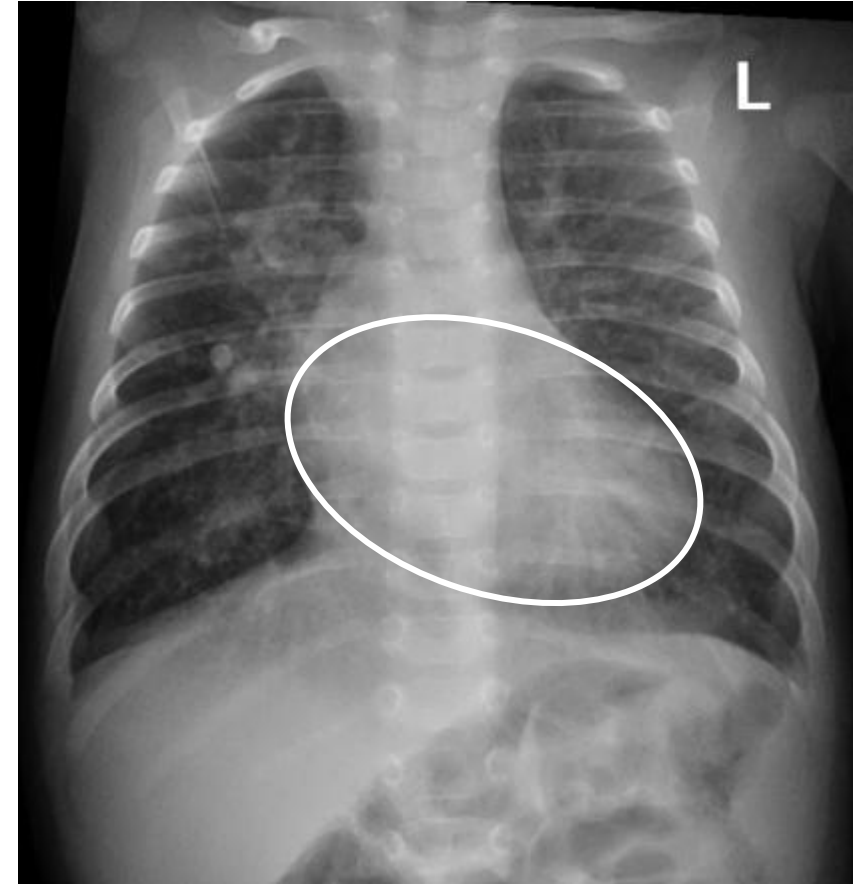

The newborn with cyanosis - CHD

- DDX: Duct dependent pulmonary circulations
 - pulmonary atresia
 - tricuspid atresia
- Truncus arteriosus



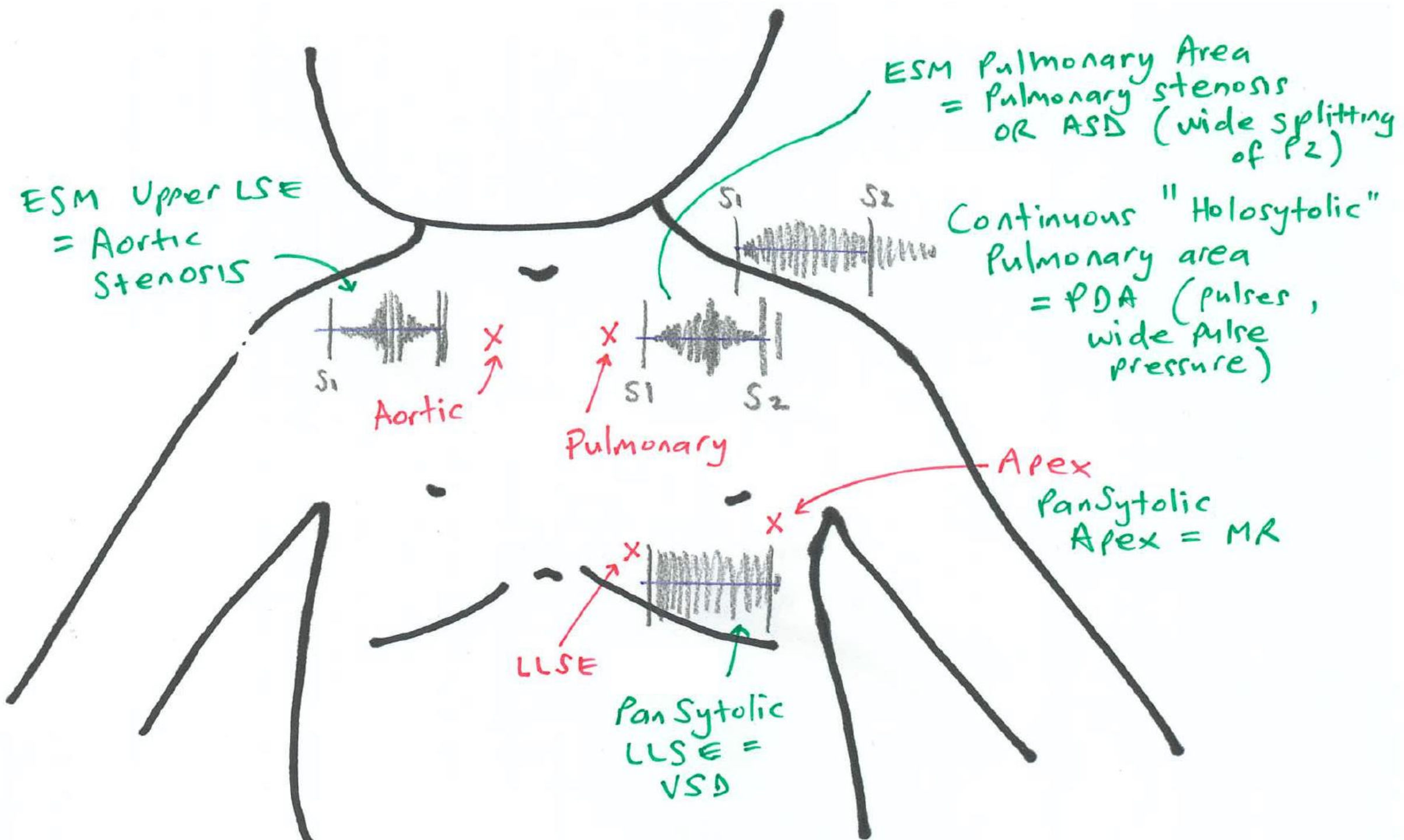

Pulmonary hypertension – clinical manifestations

- Recurrent or persistent respiratory distress
- Oxygen desaturation, with episodes of severe cyanosis
- Hepatomegaly (congested liver from right heart failure)
- Tachycardia
- Right ventricular heave
- Loud P2

Pulmonary hypertension - causes

- PPHN
- High pulmonary blood flow (VSD, ASD, PDA, AVSD)
- Pulmonary venous hypertension (mitral stenosis, TAPVD)
- Pneumonia in the highlands
 - Altitude associated hypoxic pulmonary vasoconstriction
- Chronic lung disease
 - Bronchopulmonary dysplasia, Pulmonary fibrosis (TB / HIV)
 - Pulmonary hypoplasia / CDH
- Pulmonary vascular problems
 - Pulmonary emboli, COVID-19
- Nutritional – scurvy, thiamine deficiency

Pulmonary hypertension: key concepts

- Definition: PAP mean >20mmHg
- Pulmonary vascular resistance (PVR) ↓↓ rapidly after birth, but neonates remains susceptible to stimuli that increase PVR, e.g. hypoxia
- Primary or secondary
- Pulmonary *arterial* hypertension or pulmonary *venous* hypertension
- PHT affects the function of the right ventricle (a weaker pump than the LV)
- Conditions at the time of assessment: distress, agitation, hypoxia ↑↑PVR

Pulmonary hypertension: x-ray changes

- Large pulmonary arteries
- Cardiomegaly (if right heart is failing)
- Pruning of pulmonary vascular marking (thick proximal and disappear distally)





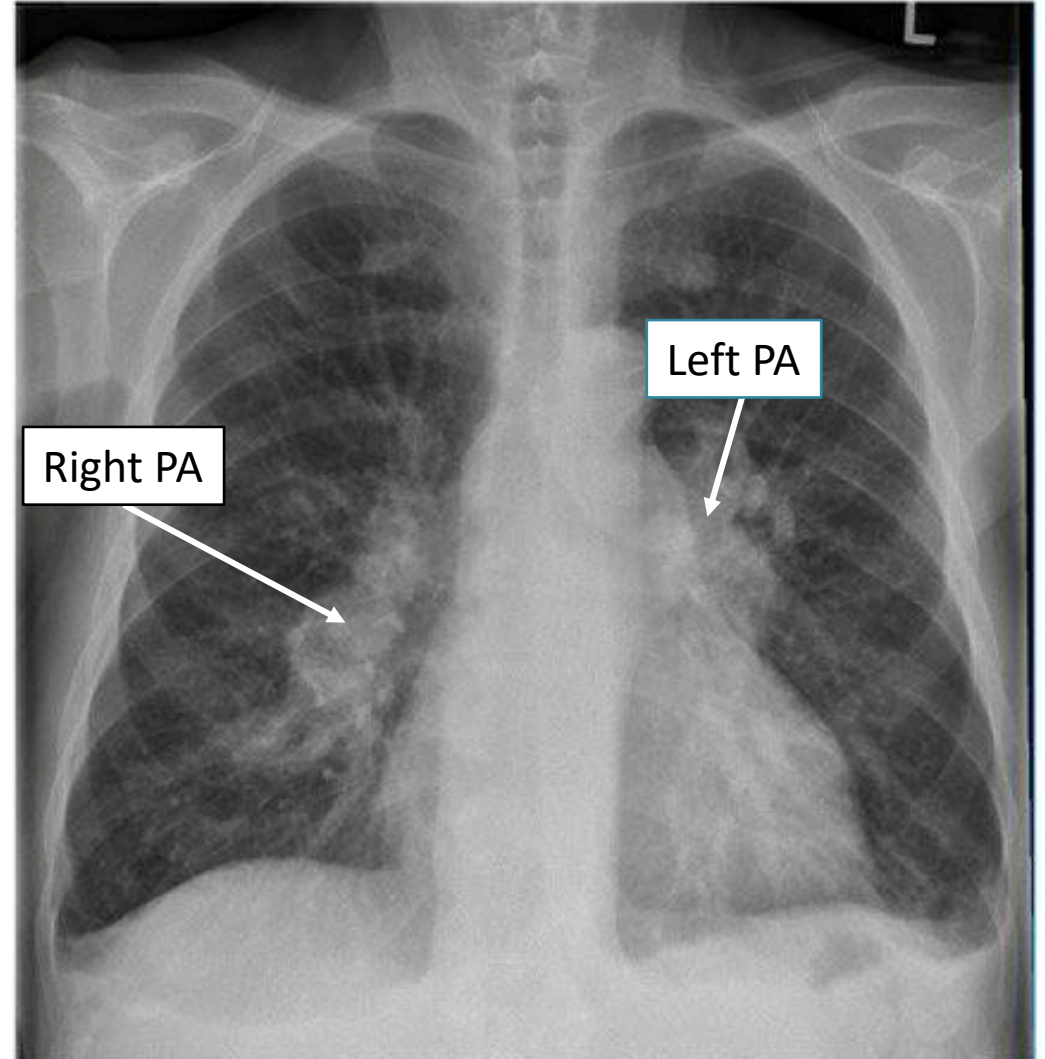

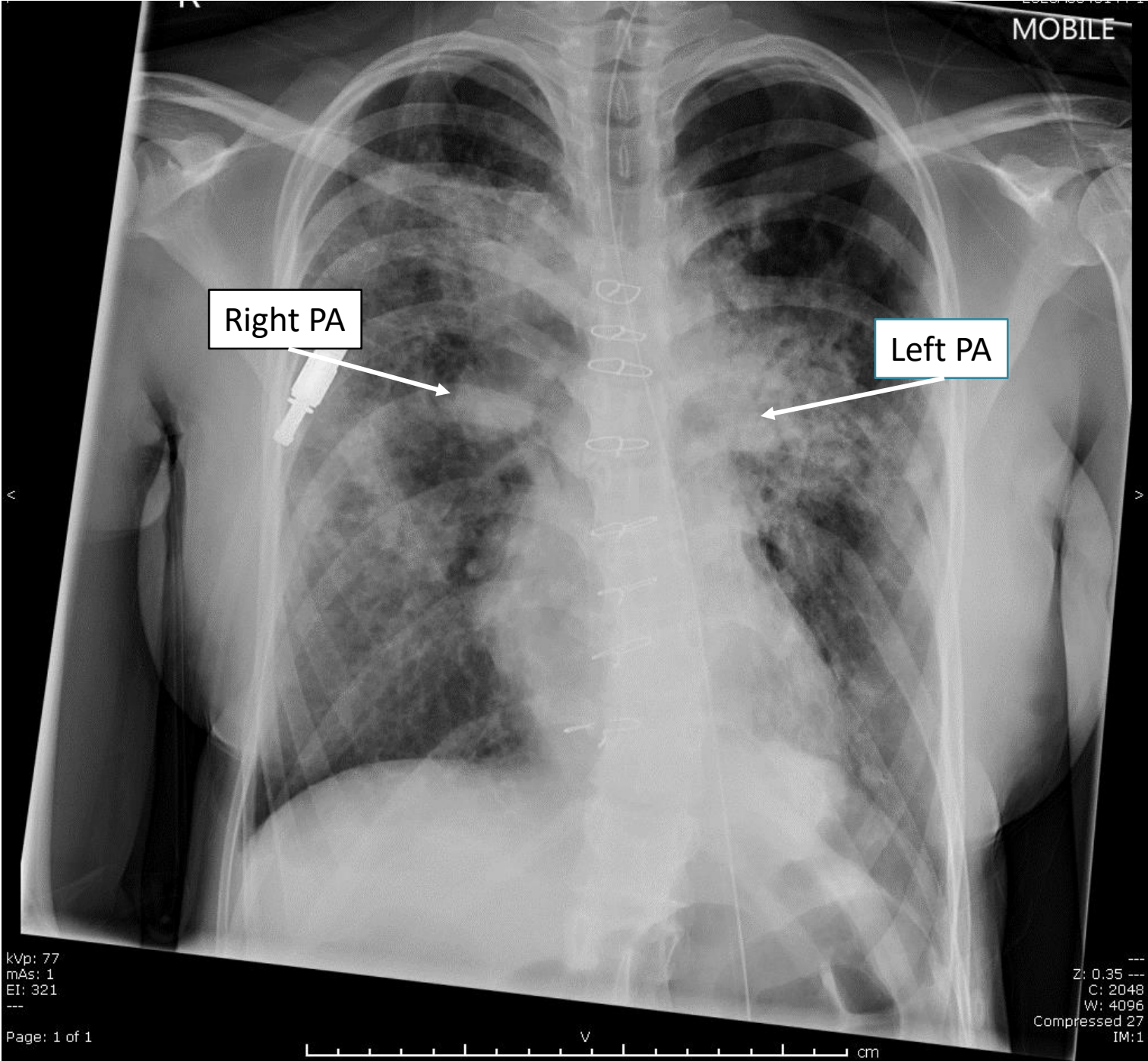

MOBILE

Right PA

Left PA

kVp: 77
mAs: 1
EI: 321

Z: 0.35 ---
C: 2048
W: 4096
Compressed 27
IM:1

Echocardiography

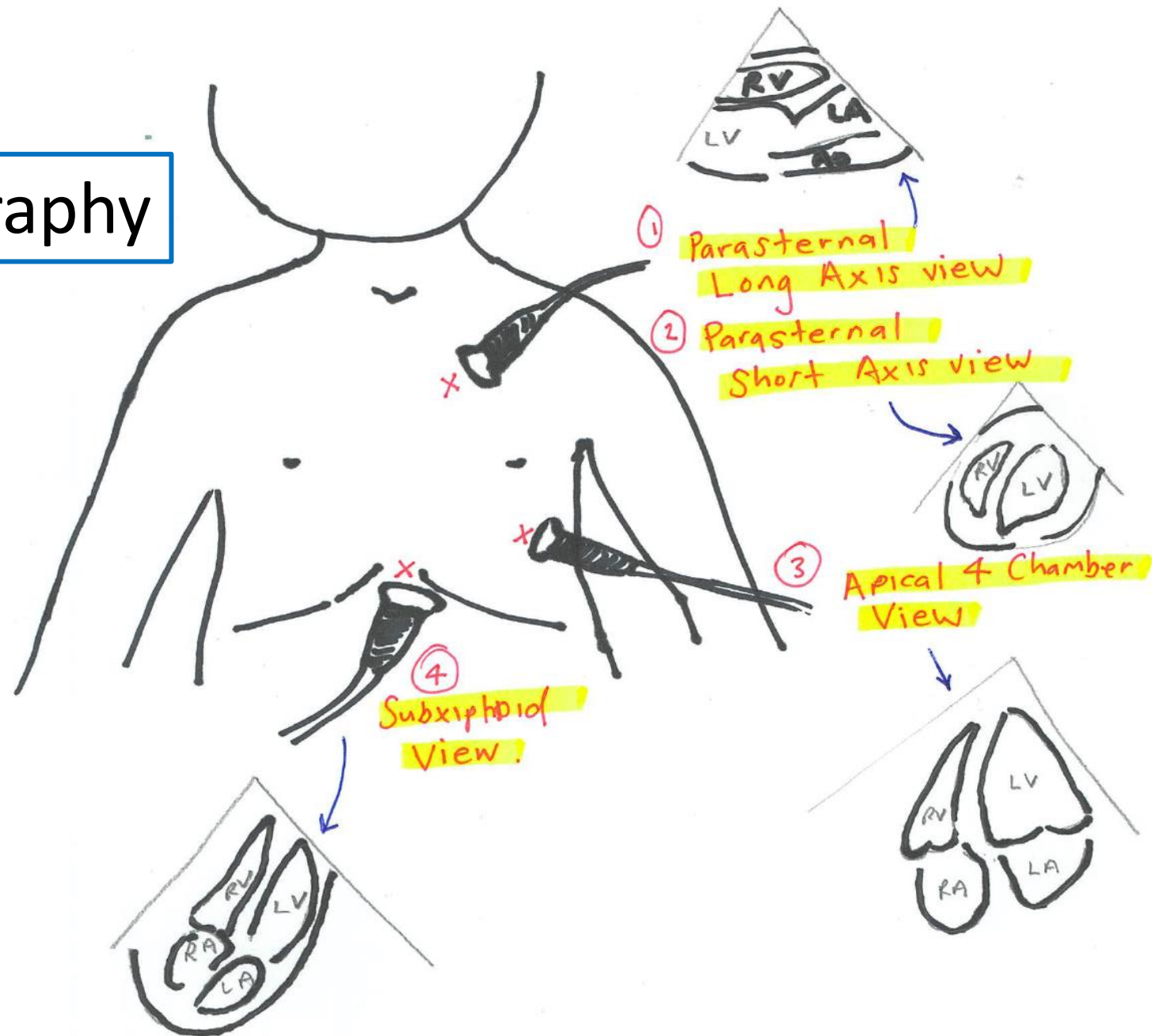

Pulmonary hypertension (parasternal short axis)



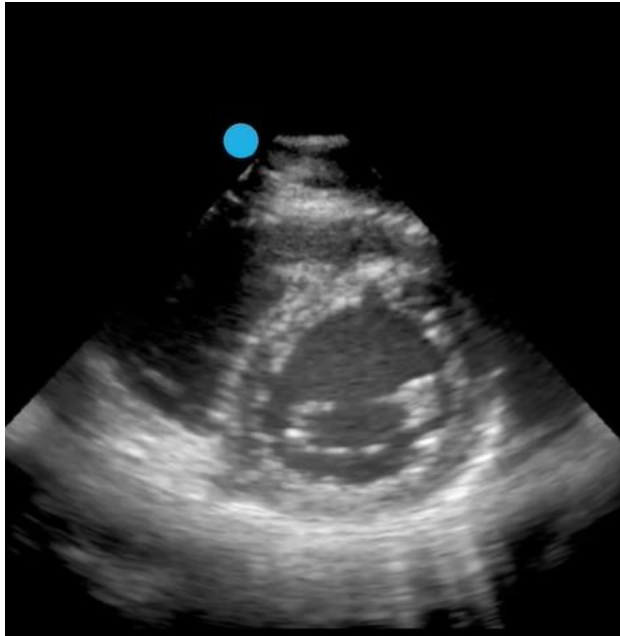

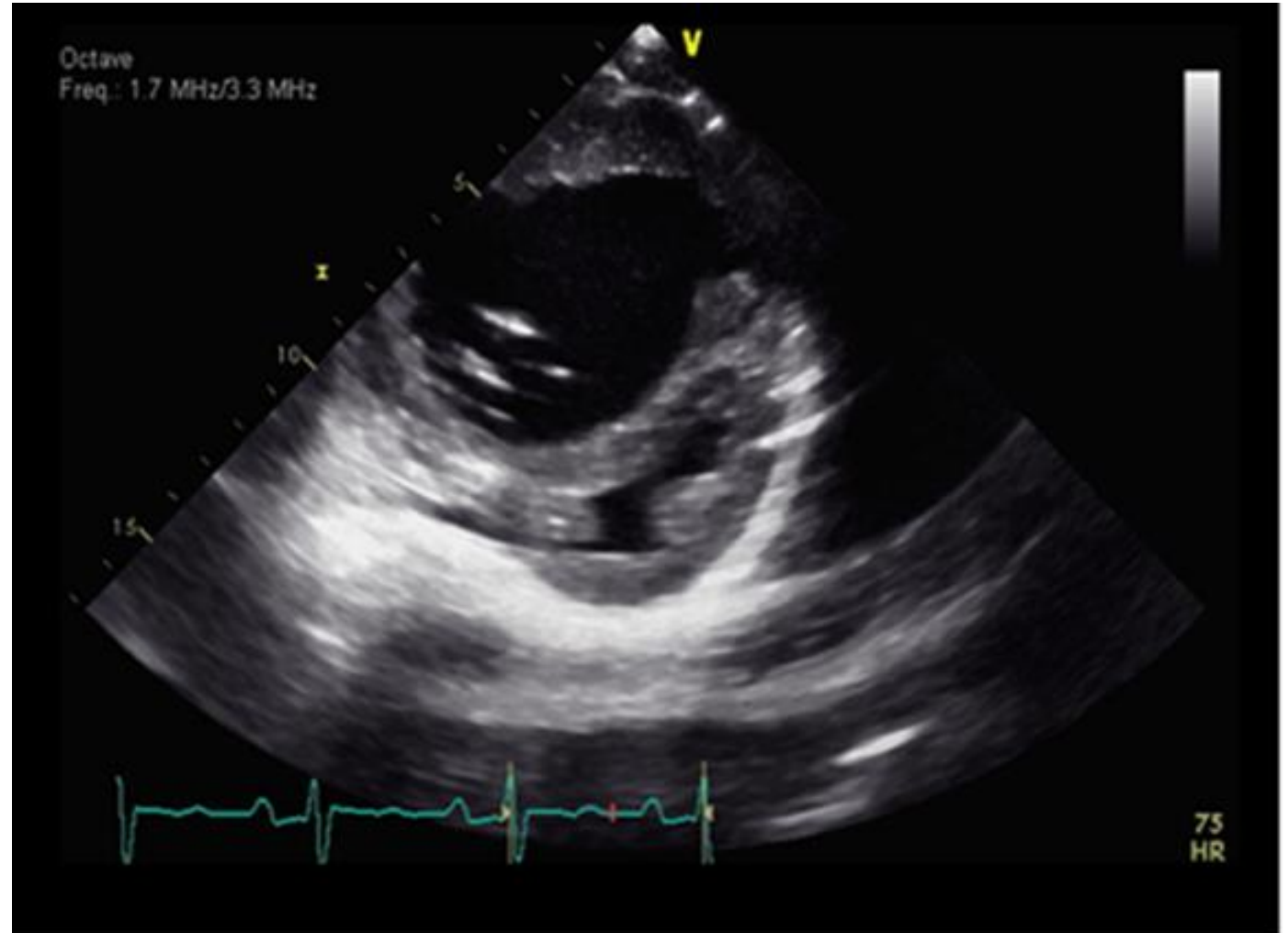

Pulmonary hypertension (apical 4 chamber)

- Right atrial enlargement
- RV enlargement
- Left shift of septum in systole
- TR



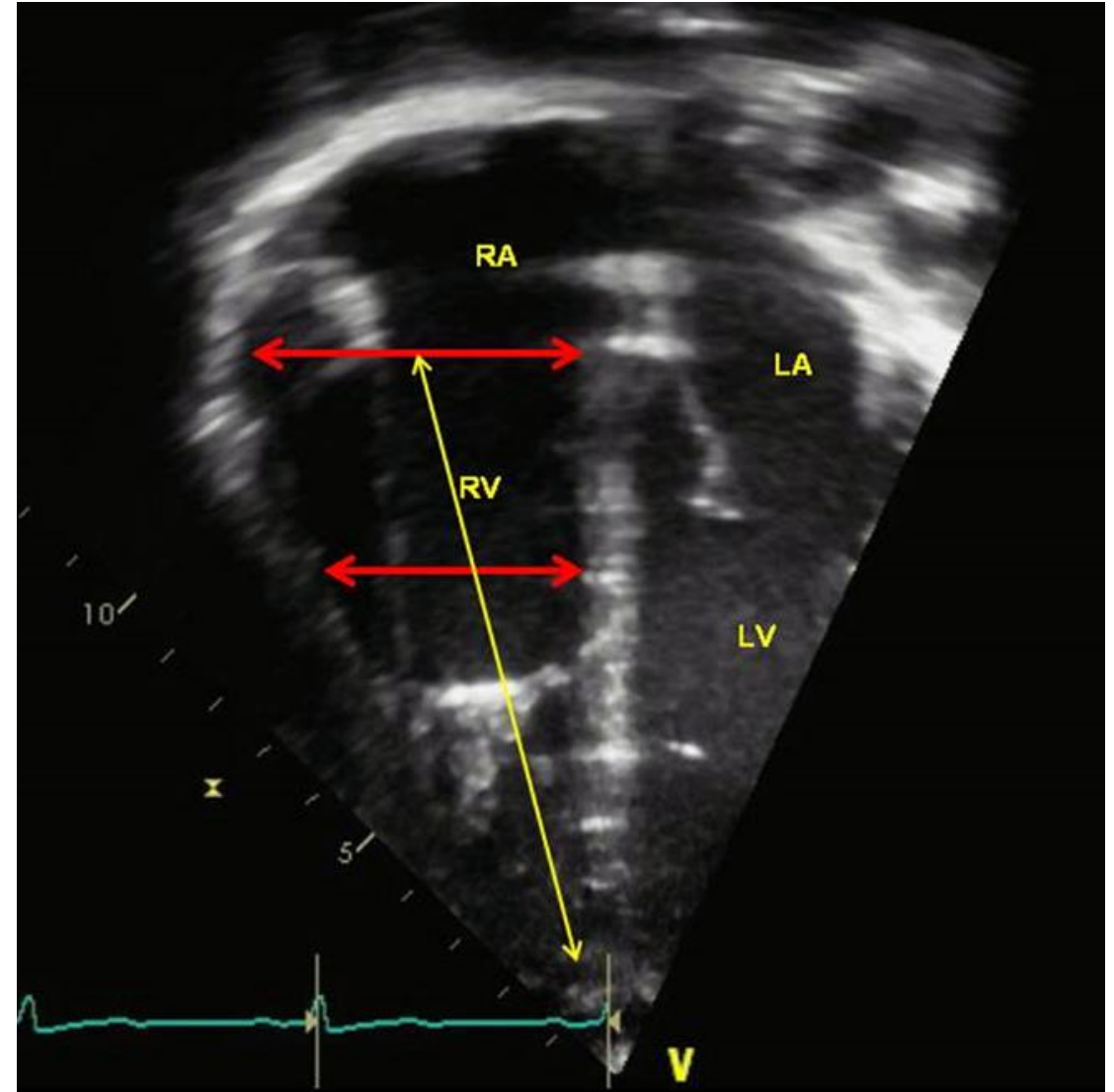

Balachandran, Harani
1066419
9/2/2004
16 YEAR
F

H

Royal Children's Hospital
CT Spiral Angiography
Coronal Lung 1_1mm
18/7/2020 4:30:39 PM
2020A0046044-1
Omnipaque

THK: 1
FFS

R

L

RD: 304
Tilt: 0
mA: 261
KVp: 100
Acq no: 14



Z: 1
C: -574
W: 1678

DFOV: 30.4x30.6cm

Compressed 11:1

IM: 69 SE: 9

Page: 68 of 176

F



Balachandran, Harani
1066419
9/2/2004
16 YEAR
F

H

Royal Children's Hospital
CT Spiral Angiography
Coronal Lung 1_1mm
18/7/2020 4:30:39 PM
2020A0046044-1
Omnipaque

THK: 1
FFS

R

L

RD: 304
Tilt: 0
mA: 261
KVp: 100
Acq no: 14



Z: 1
C: -574
W: 1678

DFOV: 30.4x30.6cm

Compressed 11:1

IM: 126 SE: 9

Page: 125 of 176

F



Investigation and treatment of pulmonary hypertension

- Find the cause(s)
- Is it cardiac or respiratory?
- Is it acute (e.g. pneumonia related hypoxia) or chronic?
- What is reversible?
 - Hypoxia – oxygen is the best pulmonary vasodilator
 - Nutrition (vitamin C, thiamine)
 - Treat heart failure
 - Sildenafil (phosphodiesterase inhibitor), pulmonary vasodilator.
 - *Do not* use if L→R shunt (e.g. VSD, ASD)

1. Parasternal long axis view



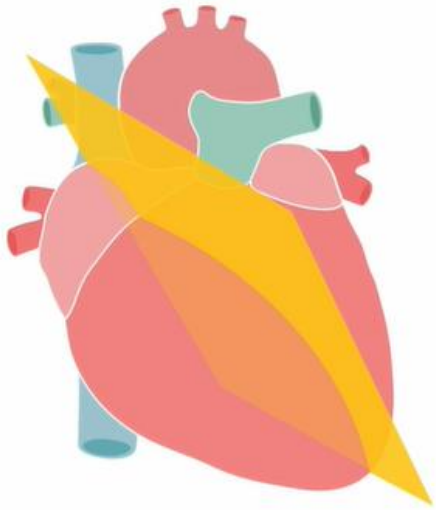

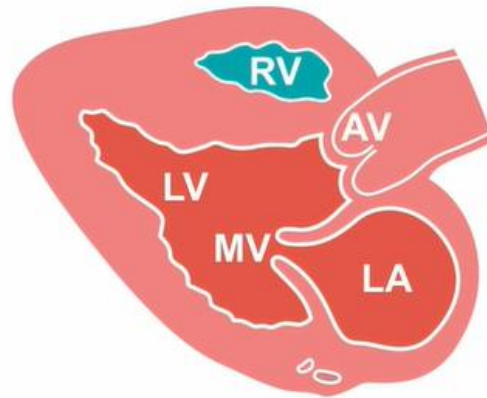

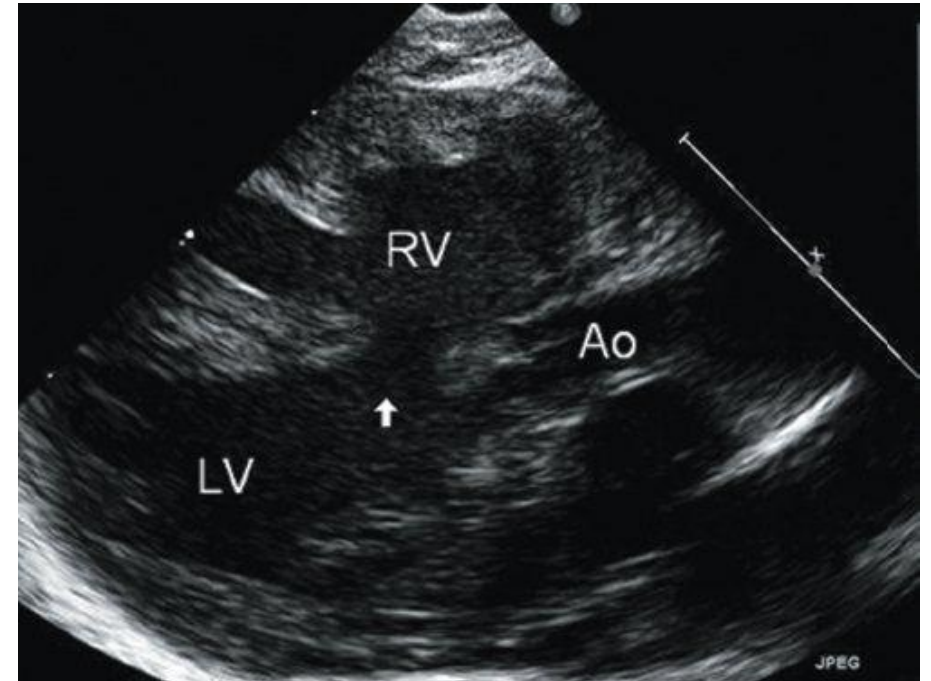

Probe placed to left of the lower third of the sternum 3rd / 4th ICS.
Probe marker pointing towards the right shoulder.

2. Parasternal short axis view



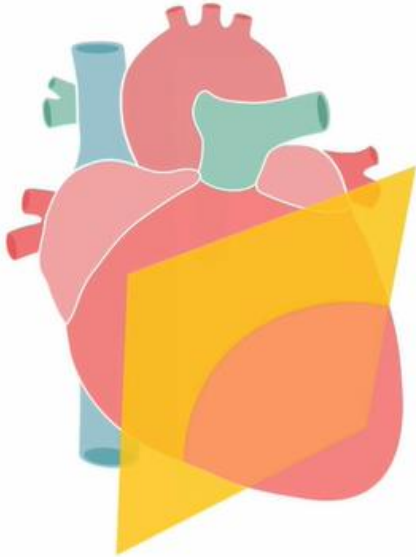

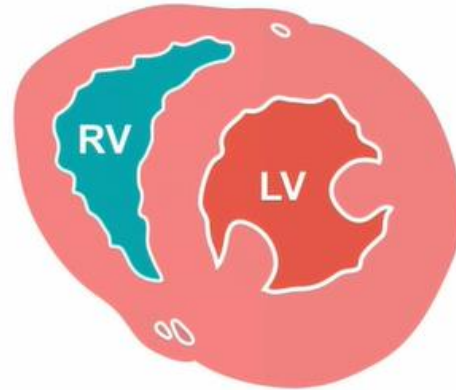

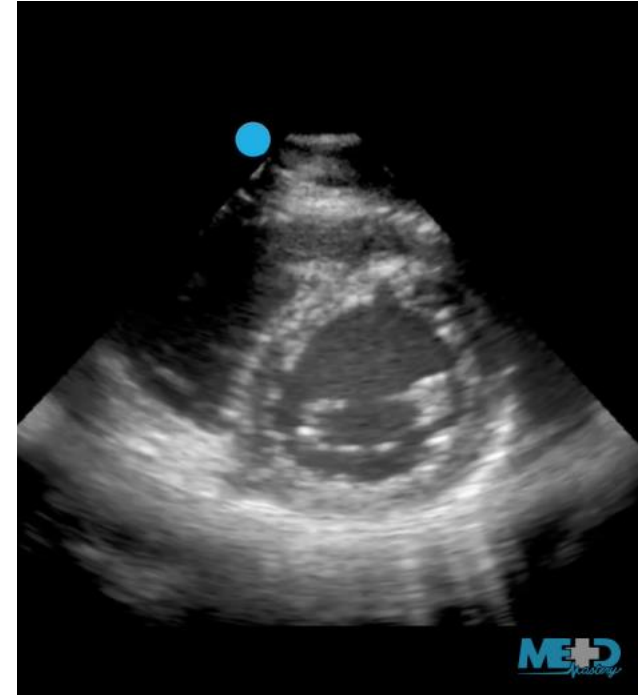

Probe placed to left of the lower third of the sternum 3rd / 4th ICS.
Probe marker pointing towards the left shoulder.

3. Apical 4-chamber view



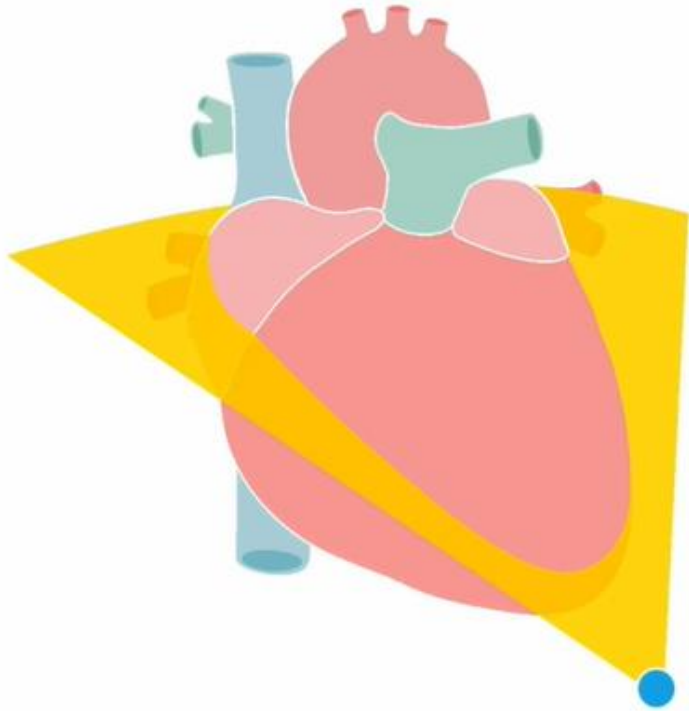

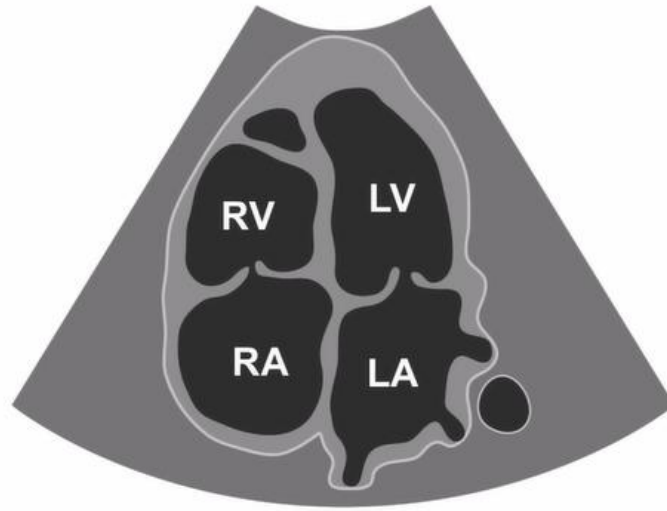

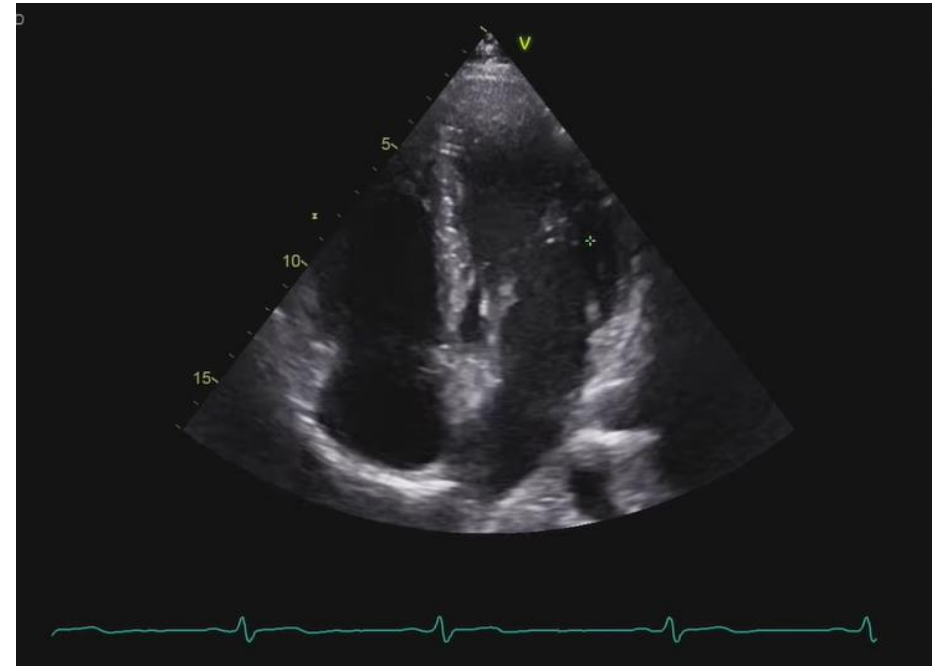

Place probe at apex, at an angle pointing towards the right shoulder.
The positioning marker on the probe faces the left shoulder

4. Sub-xiphoid view



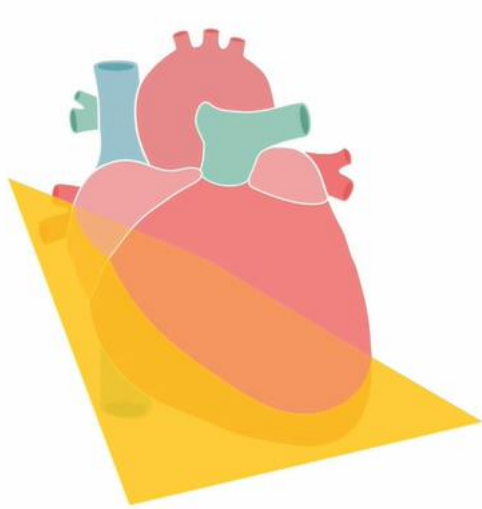

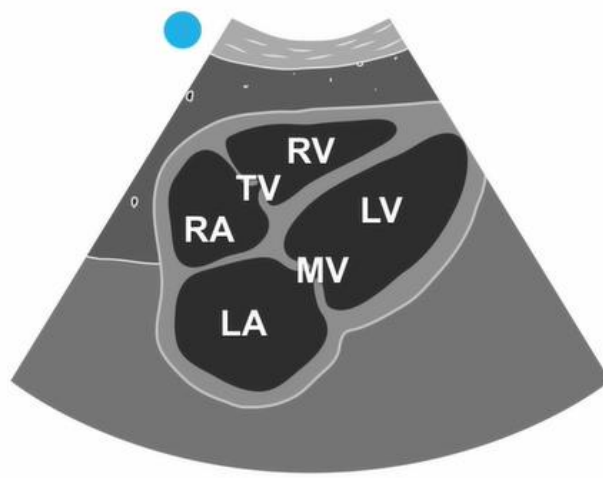

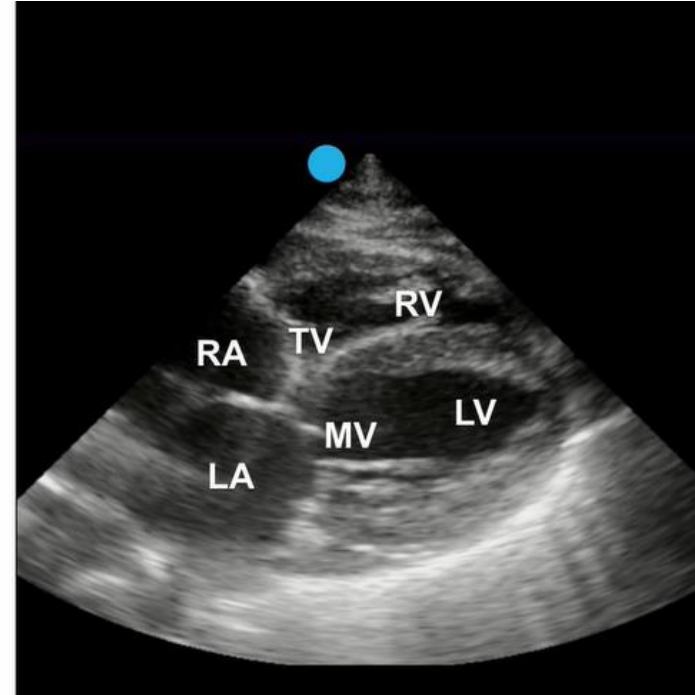

Place probe under xiphoid process
Positioning indicator to right.